

Antegrade Dissection and Reentry as Part of the Hybrid Chronic Total Occlusion Revascularization Strategy A Subanalysis of the RECHARGE Registry (Registry of CrossBoss and Hybrid Procedures in France, the Netherlands, Belgium and United Kingdom)

Supplementary material

MAEREMANS, Joren; DENS, Jo; Spratt, James C.; Bagnall, Alan J.; Stuijzand, Wynand; Nap, Alexander; Agostoni, Pierfrancesco; Wilson, William; Hanratty, Colm G.; Wilson, Simon; Faurie, Benjamin; Avran, Alexandre; Bressollette, Erwan; Egred, Mohaned; Knaapen, Paul & Walsh, Simon (2017) Antegrade Dissection and Reentry as Part of the Hybrid Chronic Total Occlusion Revascularization Strategy A Subanalysis of the RECHARGE Registry (Registry of CrossBoss and Hybrid Procedures in France, the Netherlands, Belgium and United Kingdom). In: CIRCULATION-CARDIOVASCULAR INTERVENTIONS, 10(6), p. 1-9 (Art N° e004791).

DOI: 10.1161/CIRCINTERVENTIONS.116.004791

Handle: <http://hdl.handle.net/1942/24340>

SUPPLEMENTAL MATERIAL

Supplemental Figures

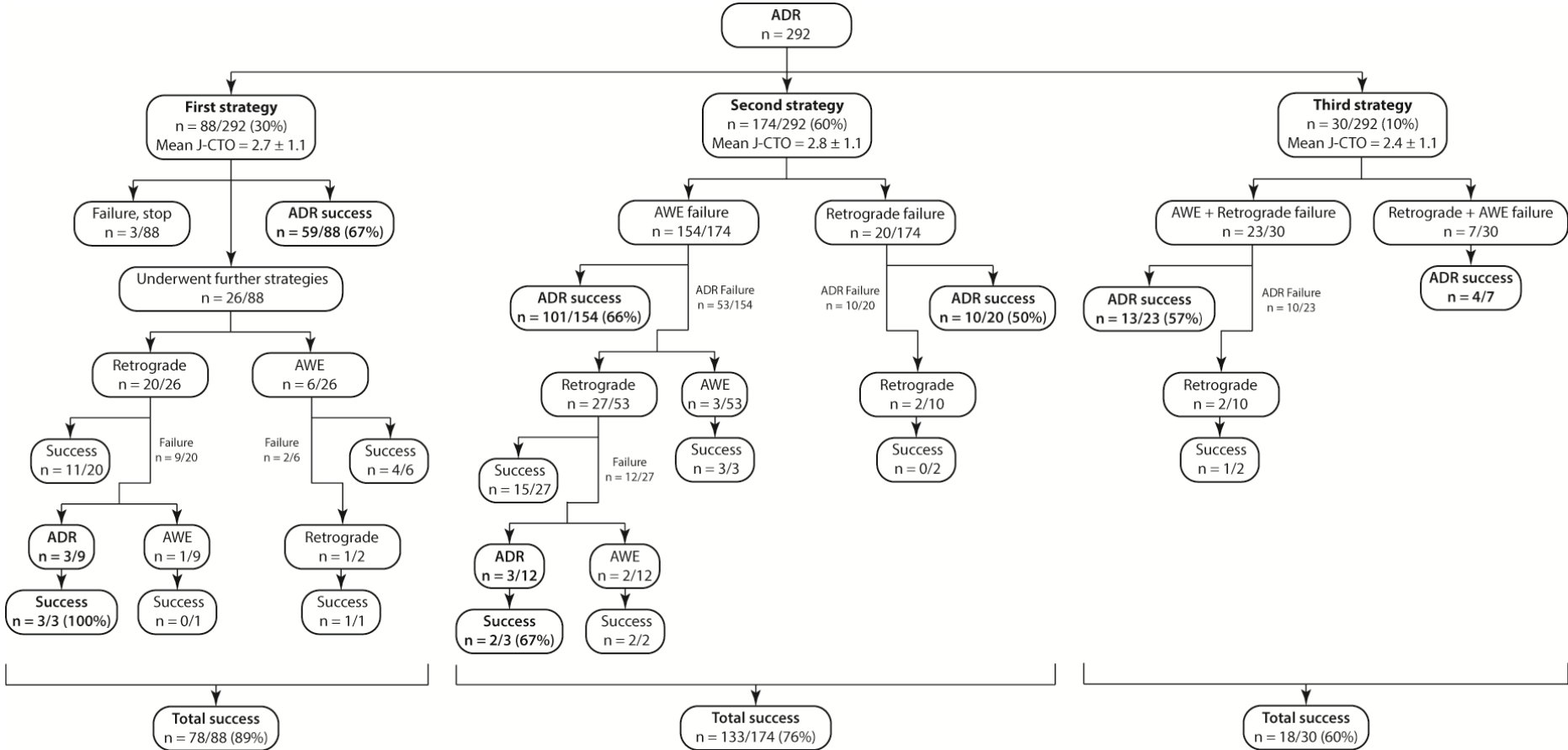

Figure Legends

Supplemental Figure 1: Schematic overview of the outcomes achieved with ADR, classified according to the application stage during the procedure. (ADR, antegrade dissection and re-entry; AWE, antegrade wire escalation)